

Heart wall

The Heart Wall

Components of the heart wall

Epicardium: Outermost serous layer

Myocardium: Middle muscle layer

Endocardium: Innermost endothelium





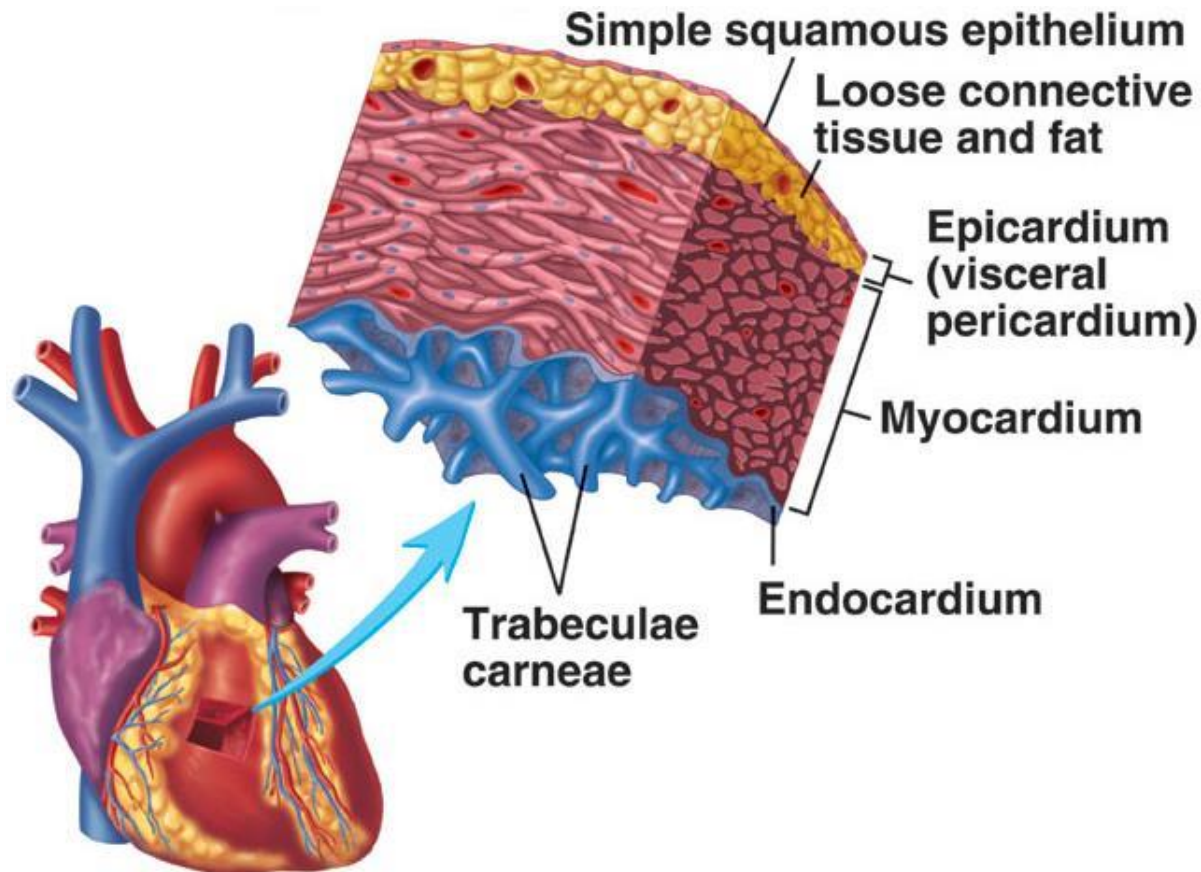

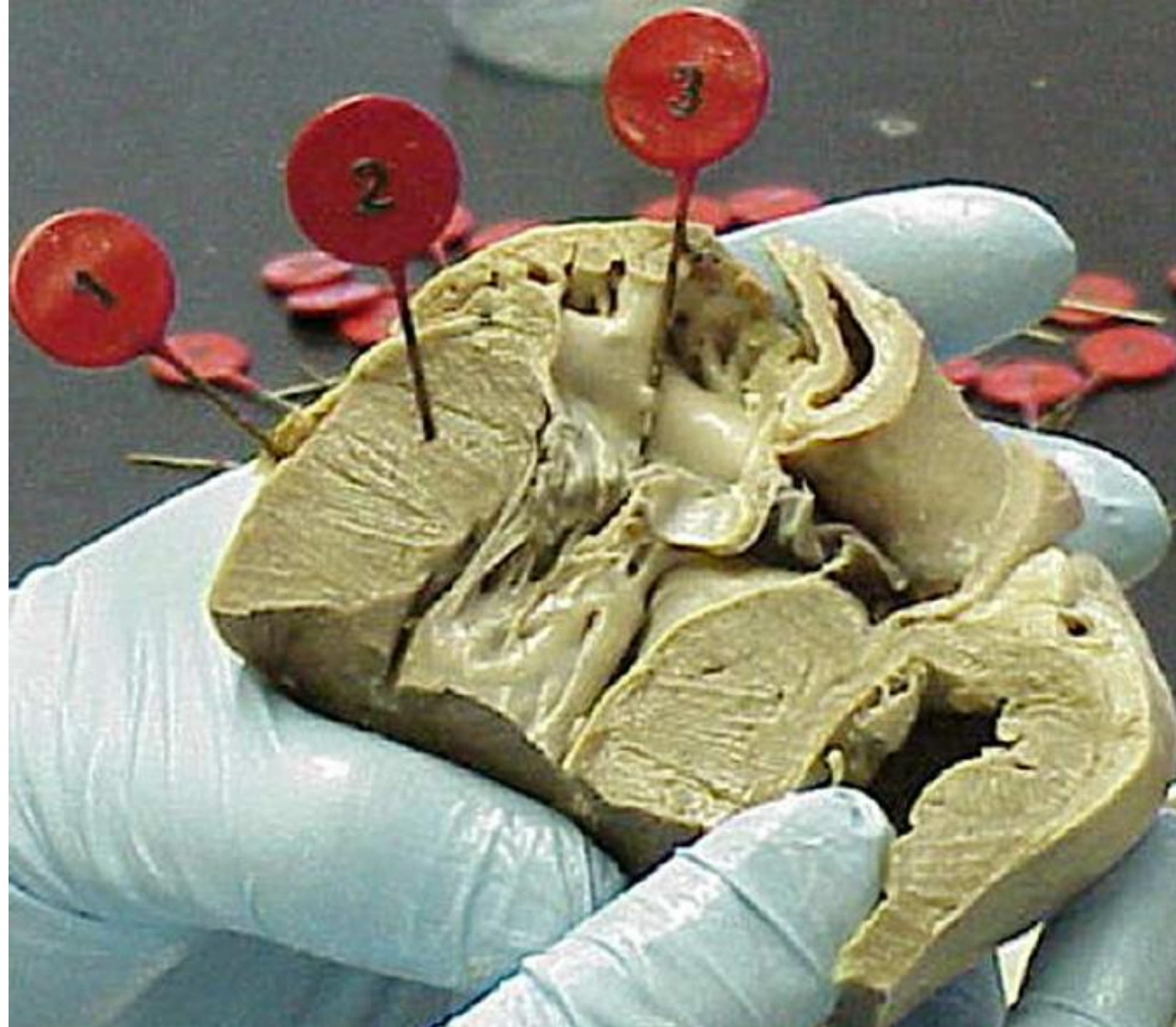

Myocardium

Atria: 2 layers

-inner longitudinal, outer circular

Ventricles: 3 layers

-outer spiraling longitudinal: arising from the cardiac skeleton (mainly fibrous trigones) fibers run towards the apex – they form a whorl: vortex of the heart

-inner spiraling longitudinal fibers: trabeculae carneae, papillary muscles

-middle circular: strong fibers

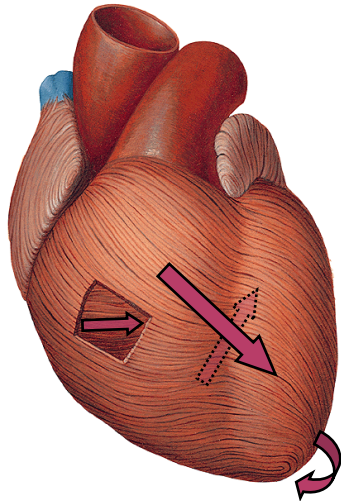

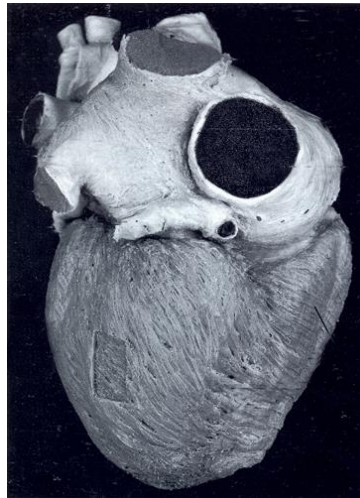

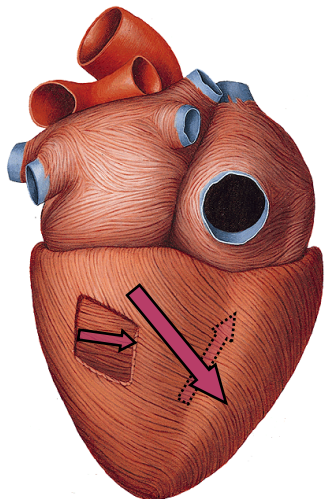

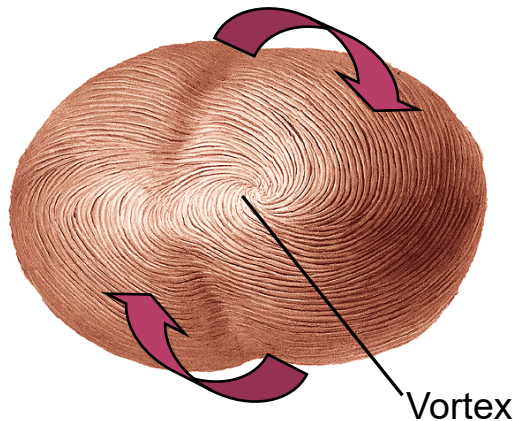

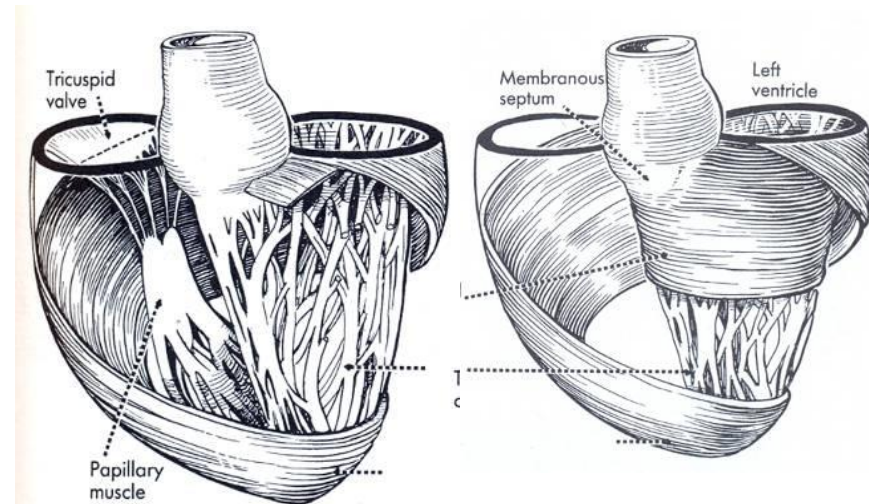

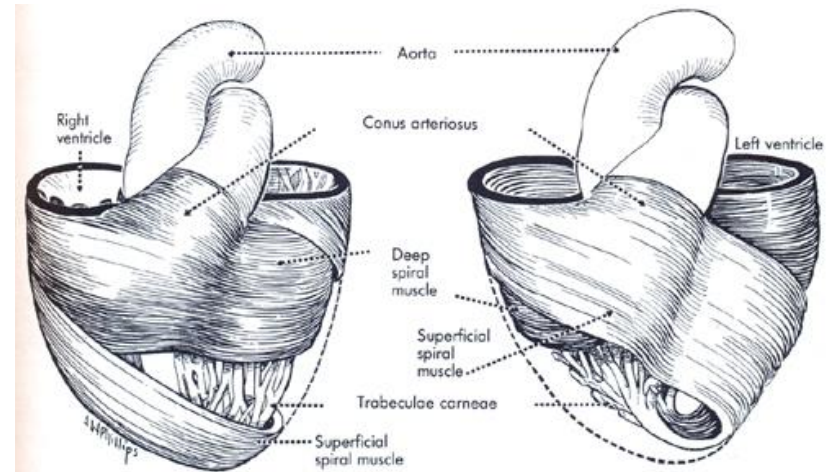

MYOCARDIUM



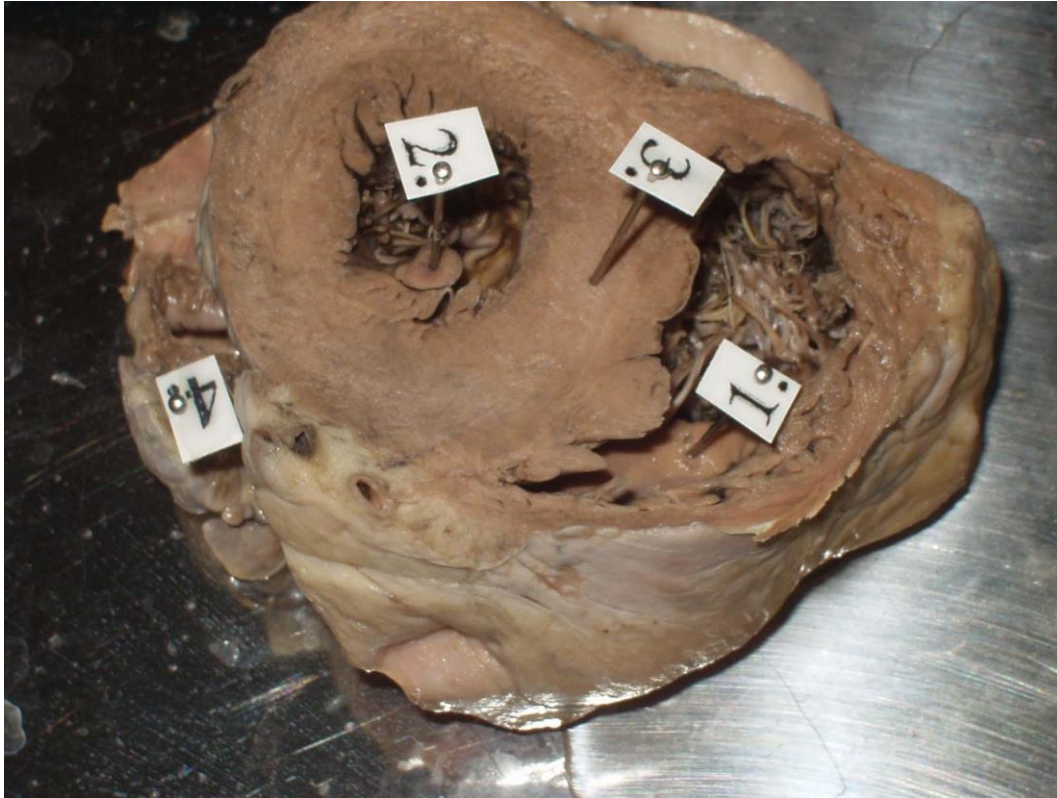

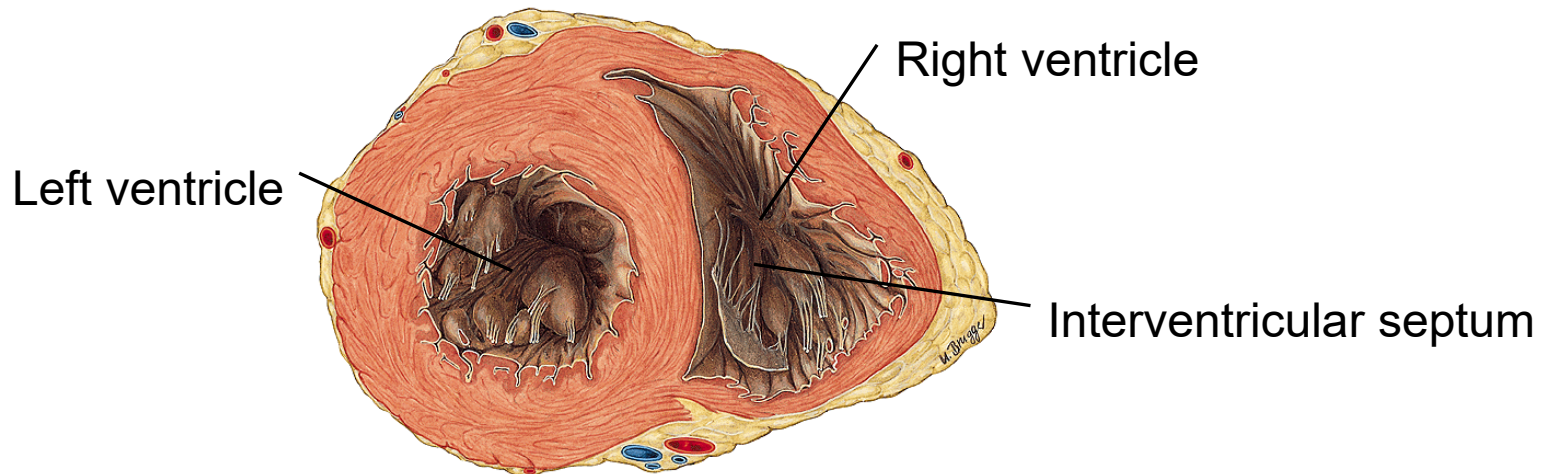

INTERVENTRICULAR SEPTUM

anterior view



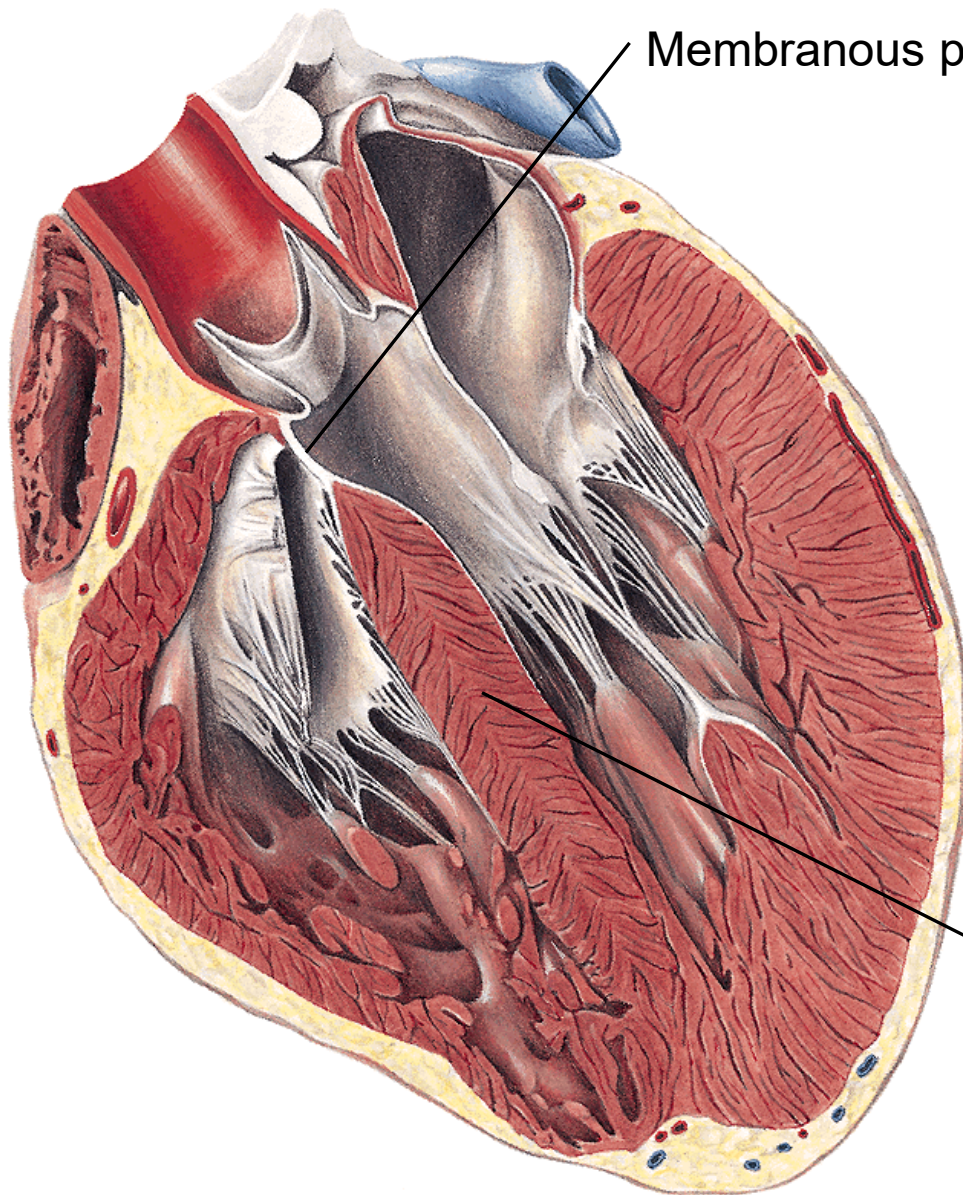

Membranous part

Muscular part



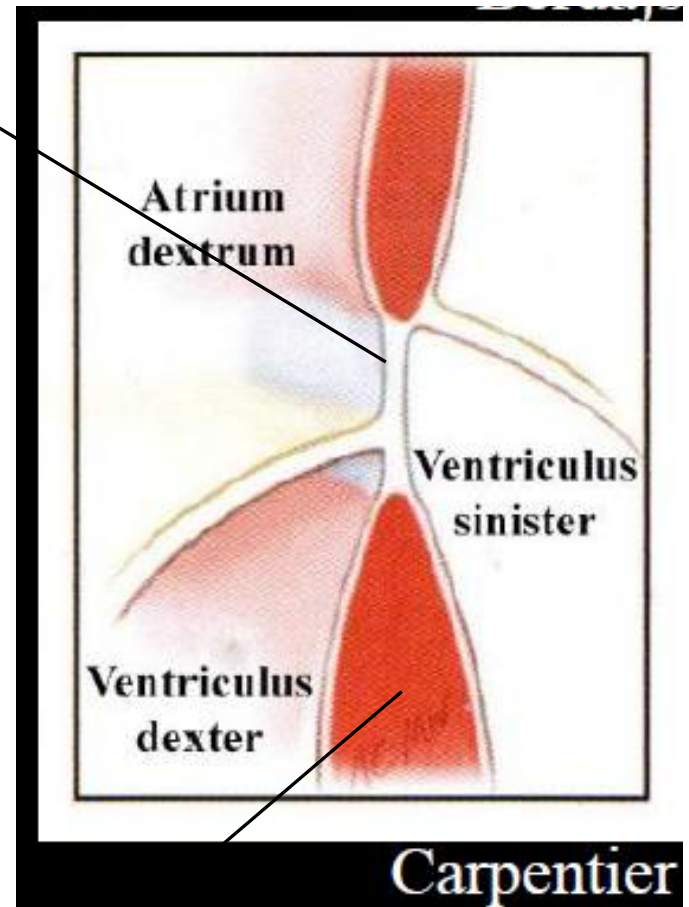

Atrium
dextrum

Ventriculus
sinister

Ventriculus
dexter

Carpentier